Aneurisma hipofisario tratado
con dispositivo Flow Diverter
tipo SURPASS EVOLVE



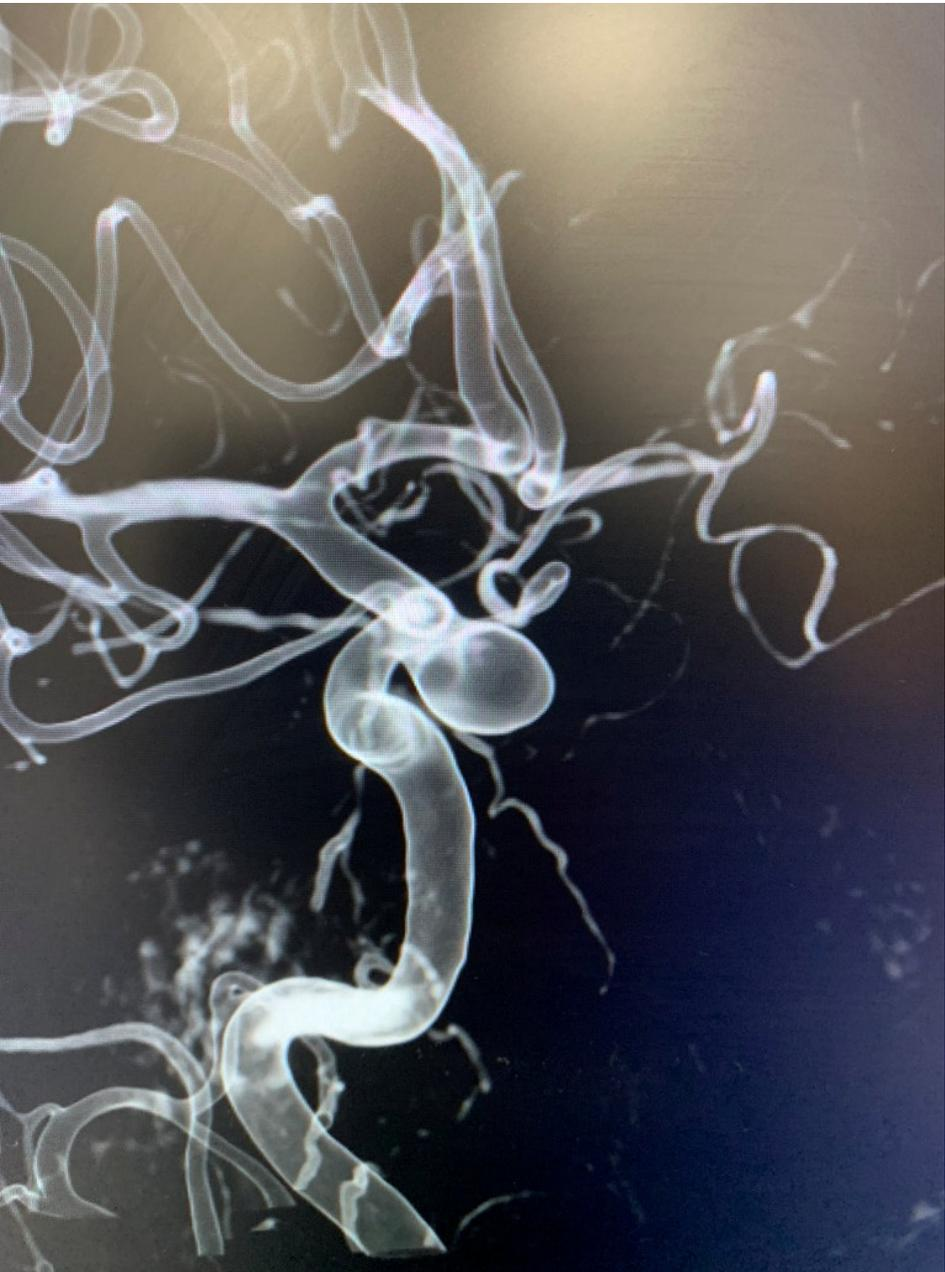

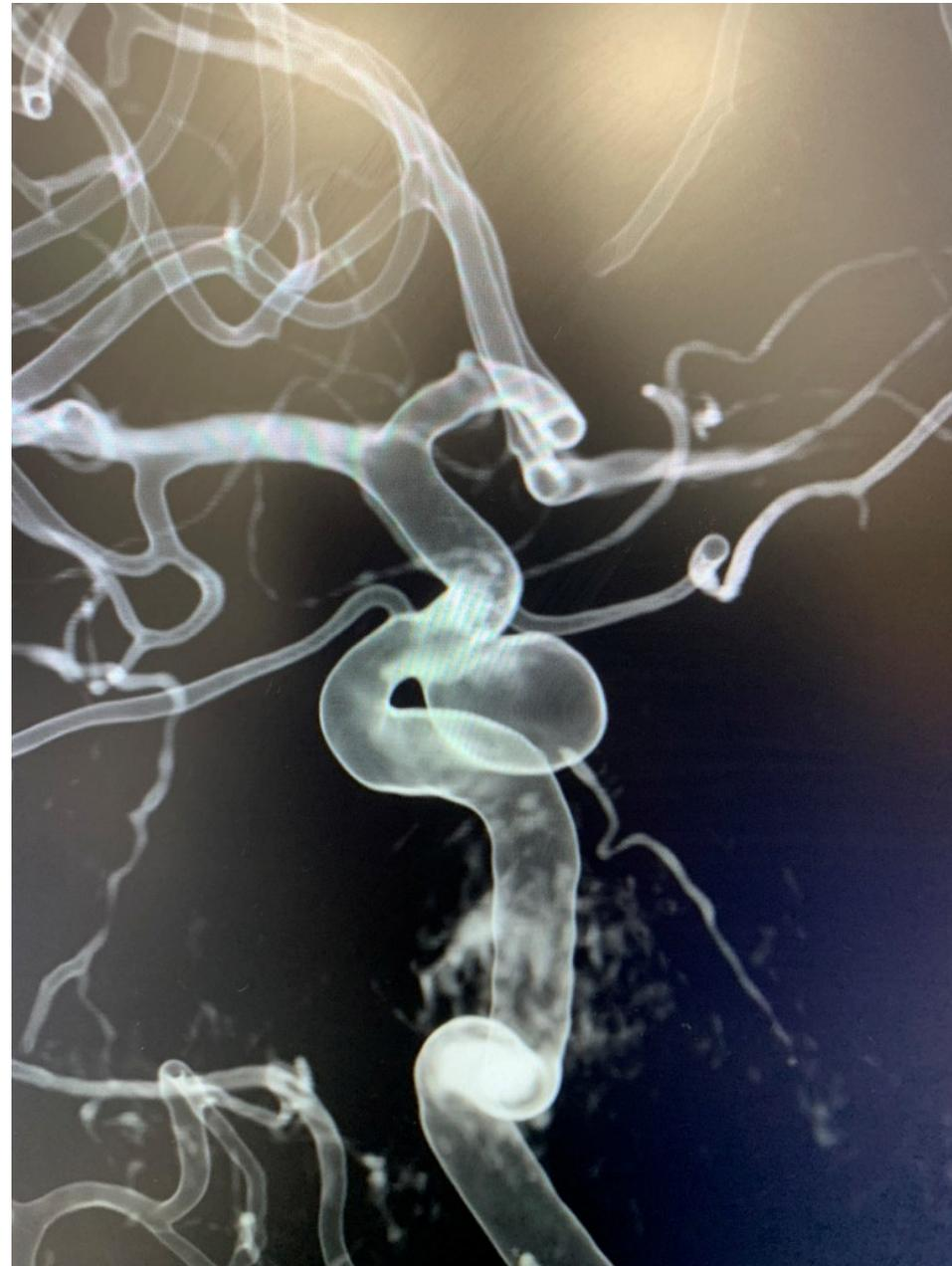

Planificación



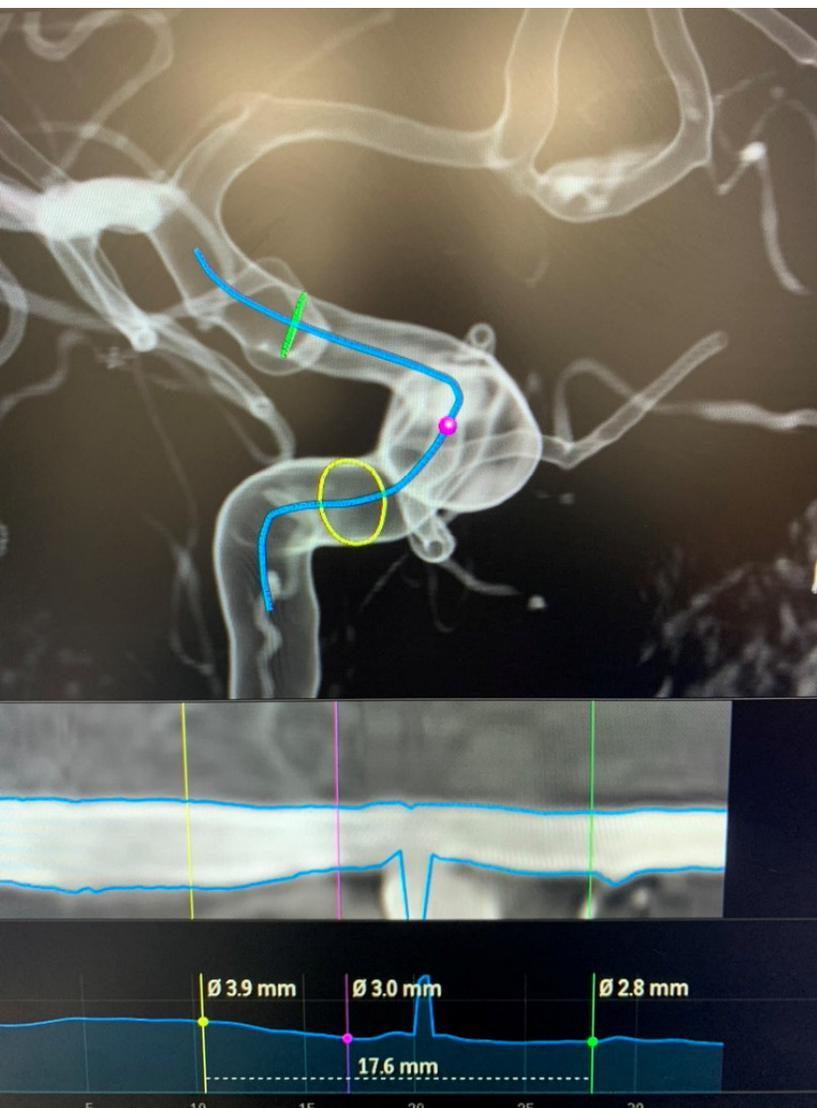

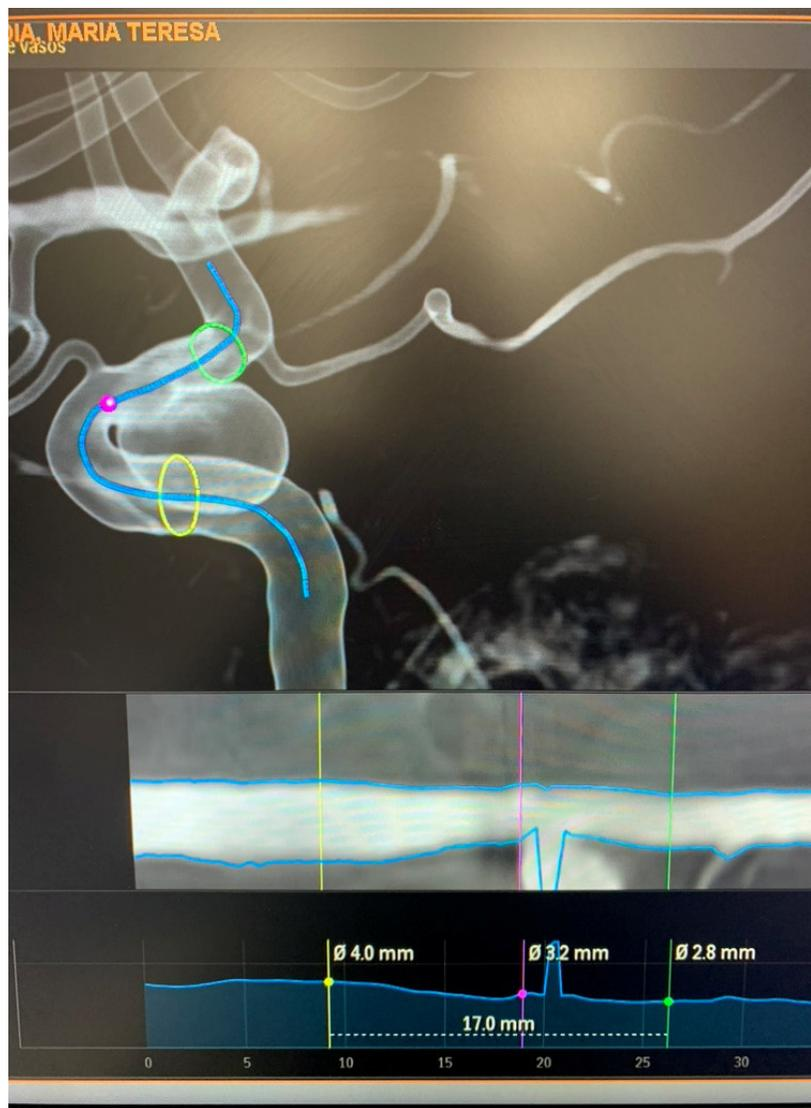

Resultado



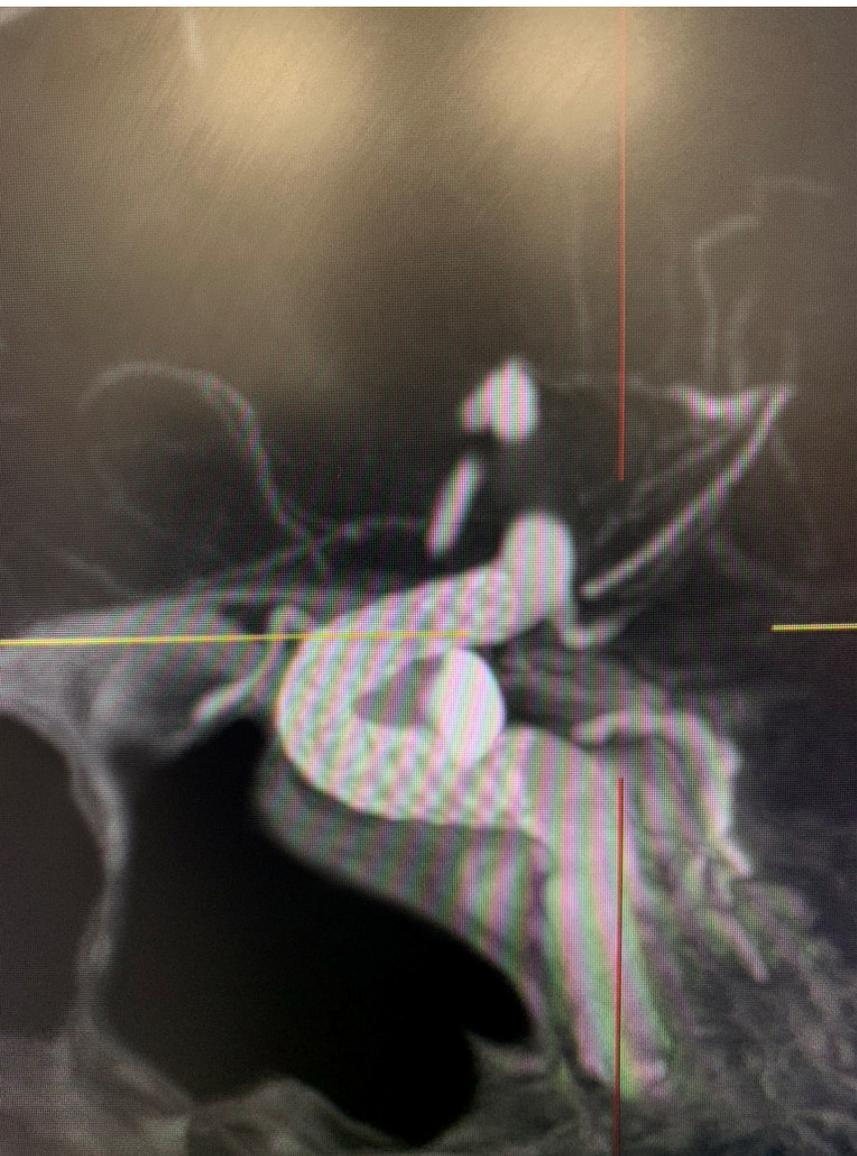

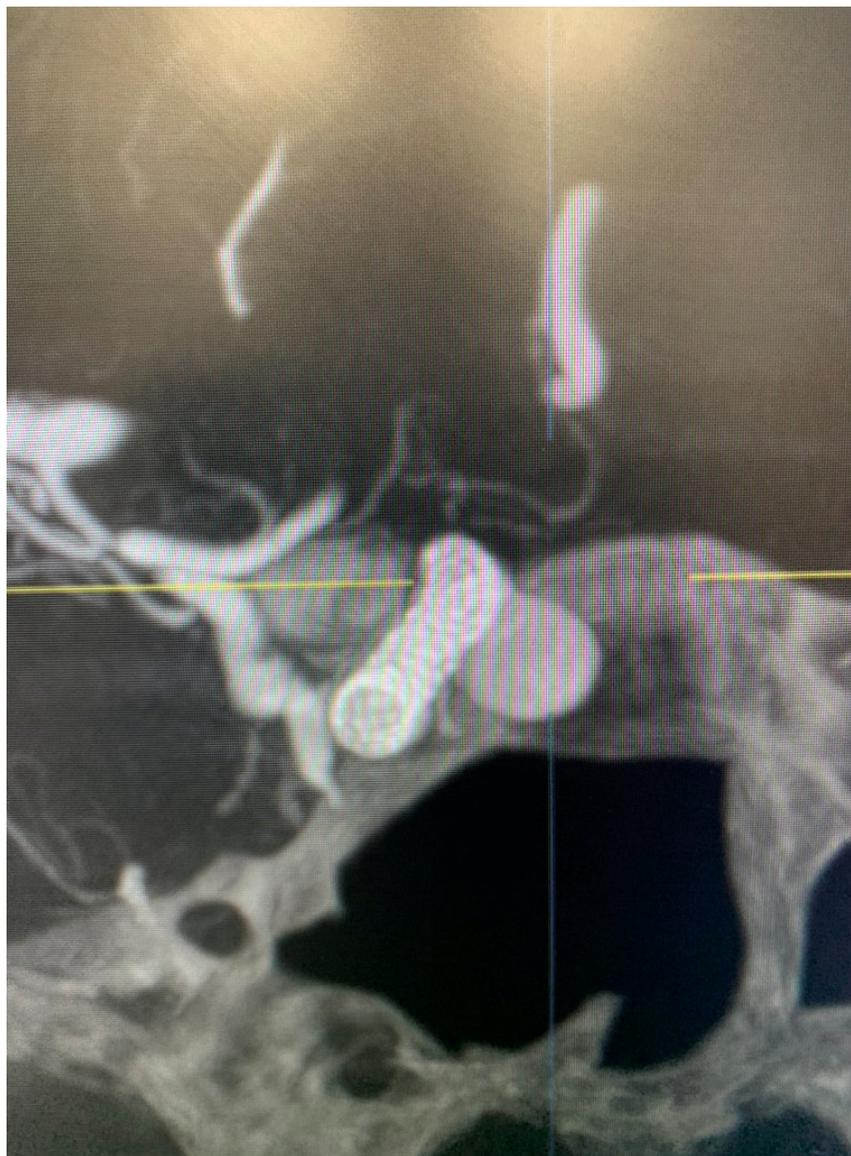

Detalle de imagen: Hipófisis (A), Aneurisma con contraste estancado (B)

